MANYA MALOTH 25/08/2020 17:51:09

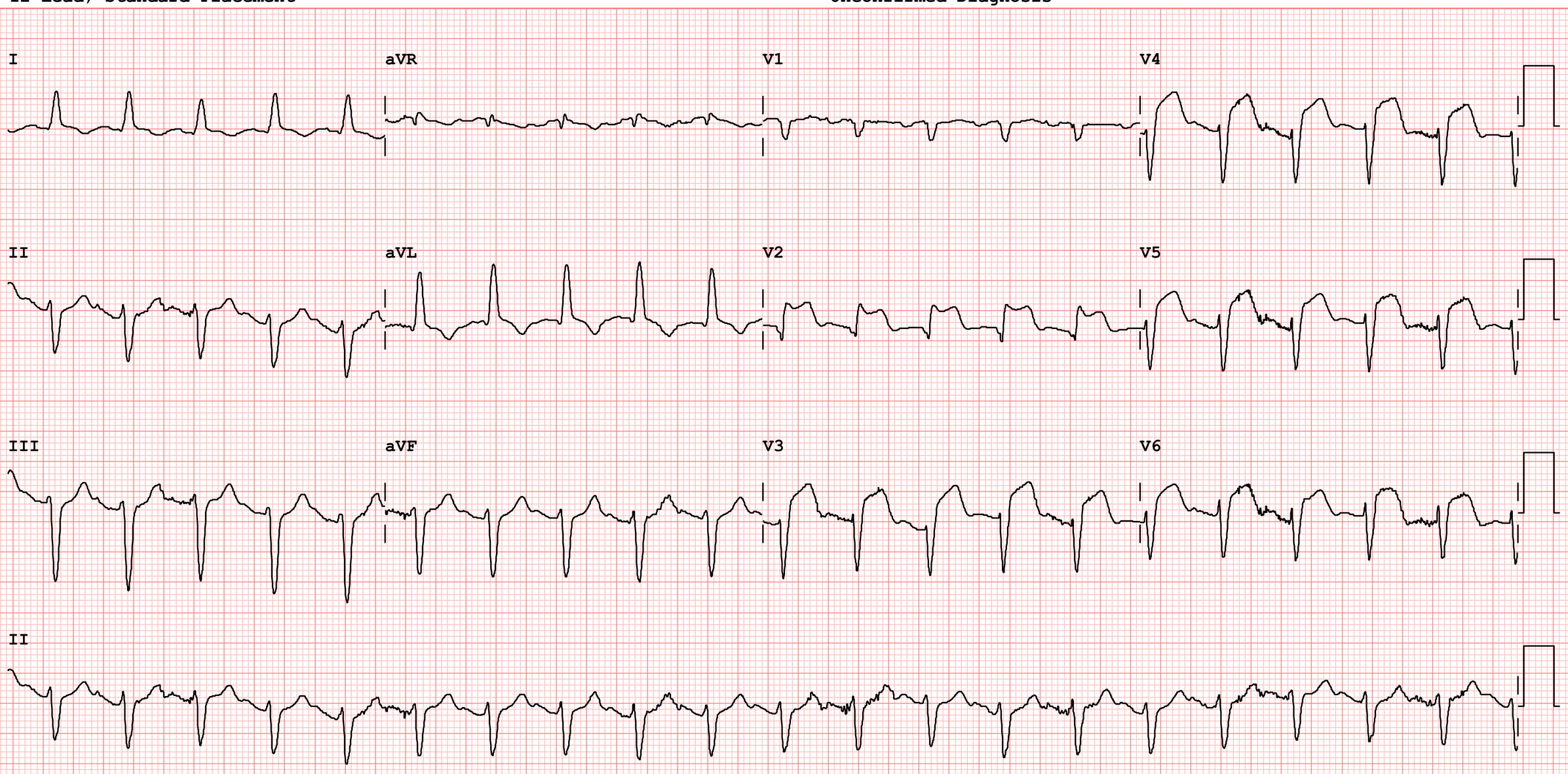
75 Years Male SRINIVASA HEART CENTRE,HNK,WGL.

Rate	124	. SINUS TACHYCARDIA.....rate> 99
RR	484	. LEFT ANTERIOR FASCICULAR BLOCK.....axis(240,-40), init forces inf
PR	159	. ANTEROLATERAL INFARCT, ACUTE (LAD).....ST >0.20mV, V2-V6,I,aVL
QRSD	104	
QT	309	
QTcB	444	
QTcF	394	
--AXIS--		
P	-36	
QRS	-59	
T	105	

- ABNORMAL ECG -

>>> Acute MI <<<

12 Lead; Standard Placement Unconfirmed Diagnosis



Device: Speed: 25 mm/sec Limb: 10 mm/mV Chest: 10.0 mm/mV F 60~ 0.15-150 Hz 100B CL P?